Muscles models

Superficial muscles of the head and neck, anterolateral view



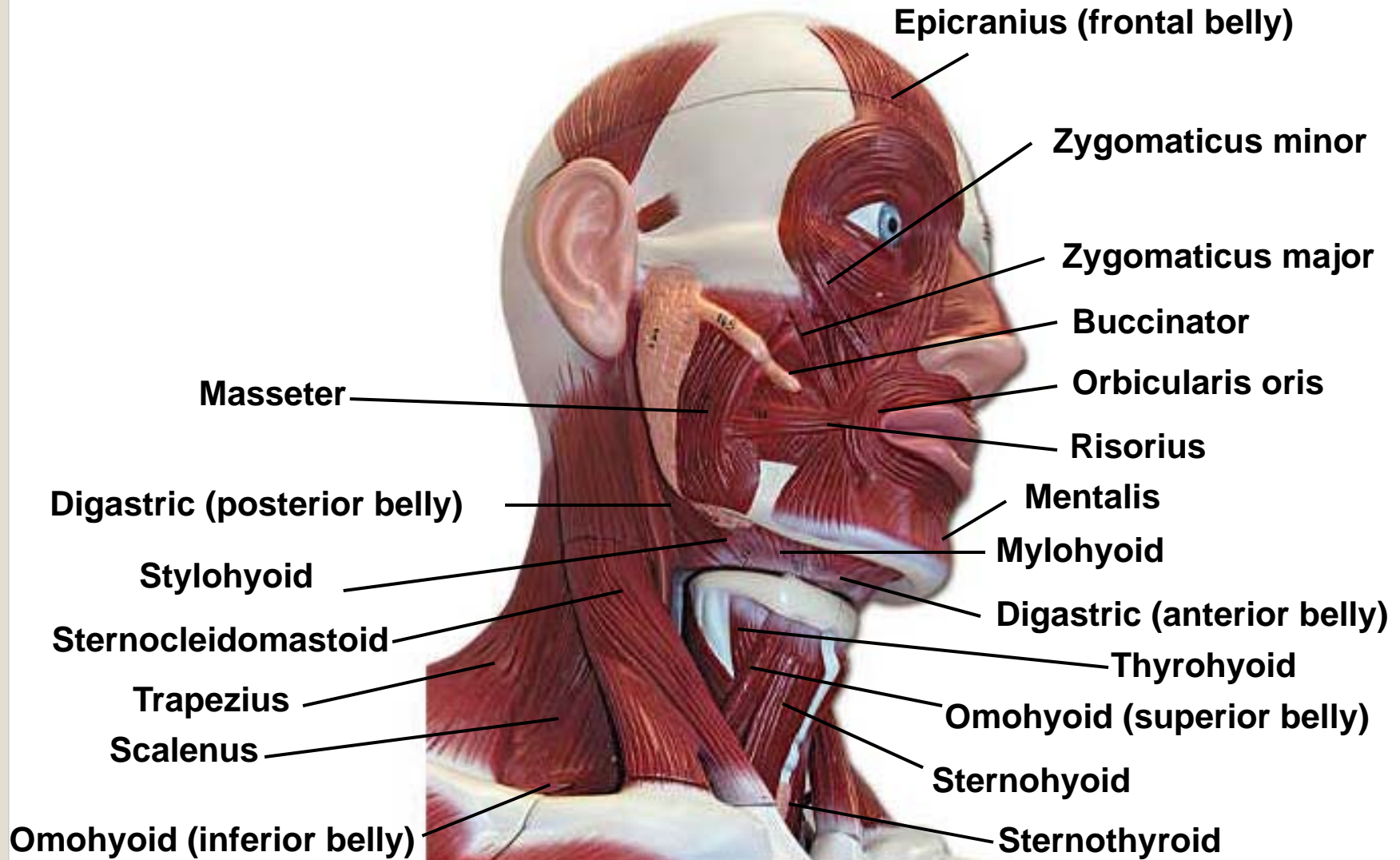

Deep muscles of the head and neck, anterolateral view



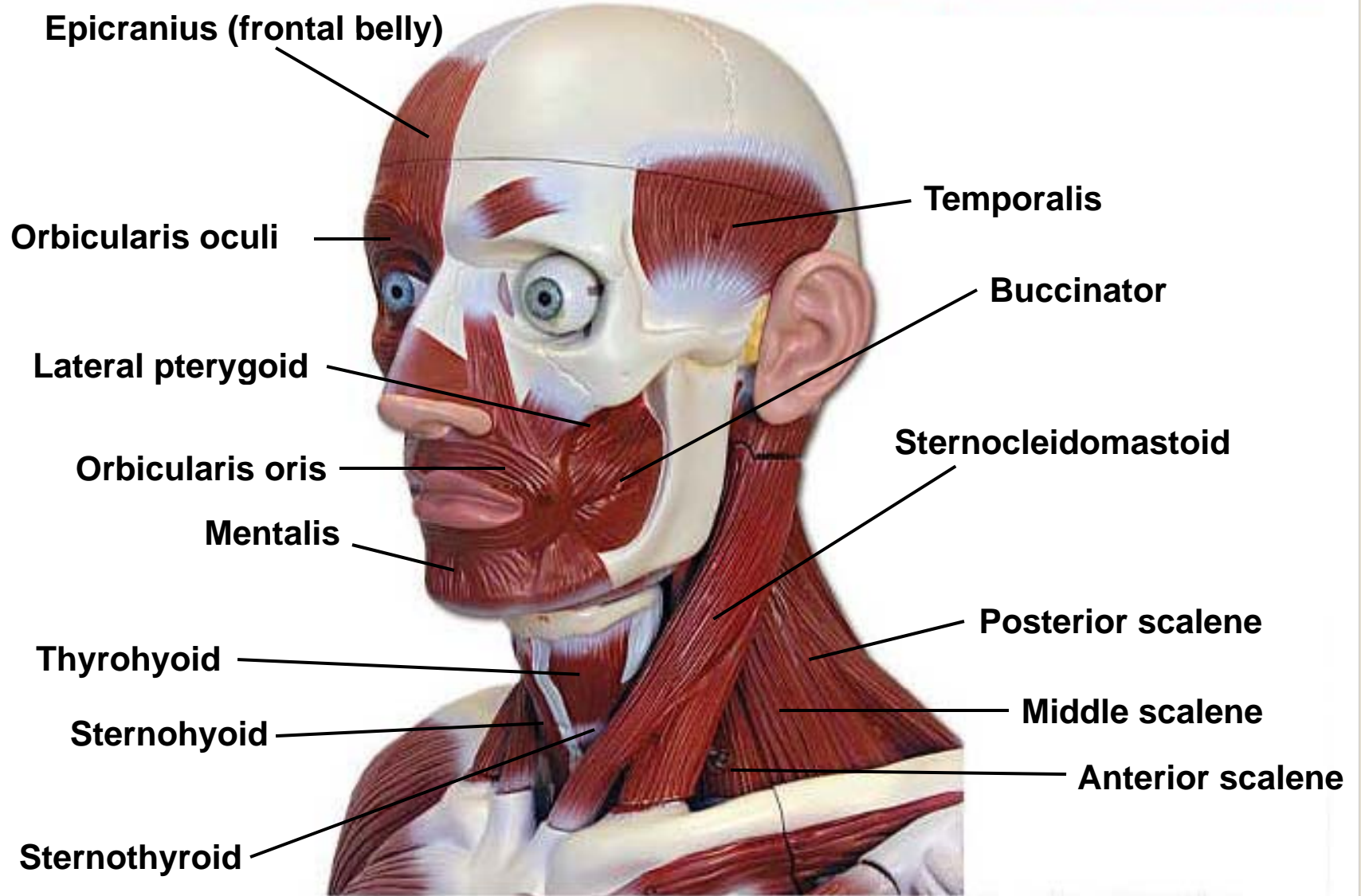

Muscles of the head, neck and trunk; lateral view



Muscles of the head and neck, anterior view



Muscles of the scapula, arm, and forearm, anterior view, left side



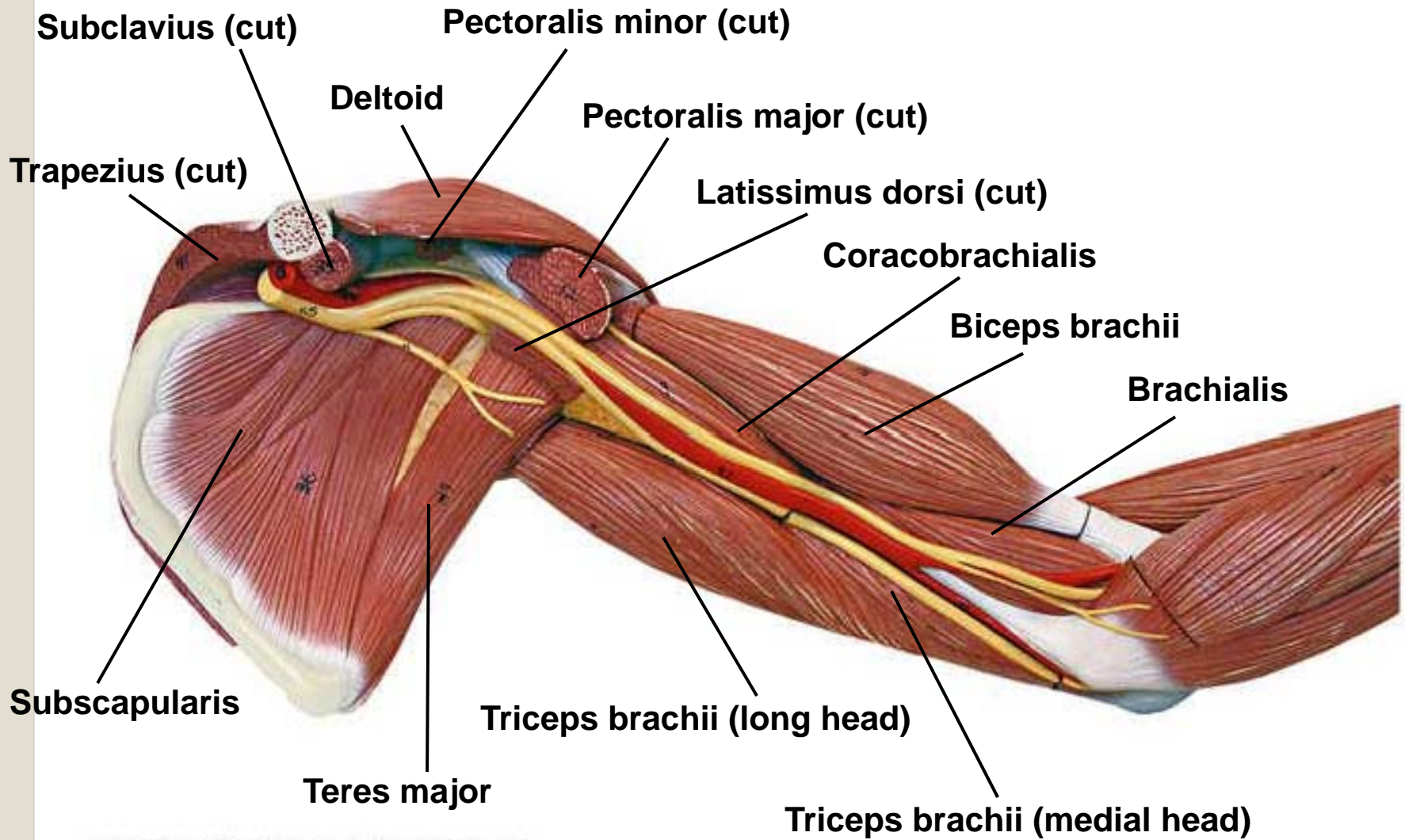

Superficial muscles of the scapula and arm, posterior view.



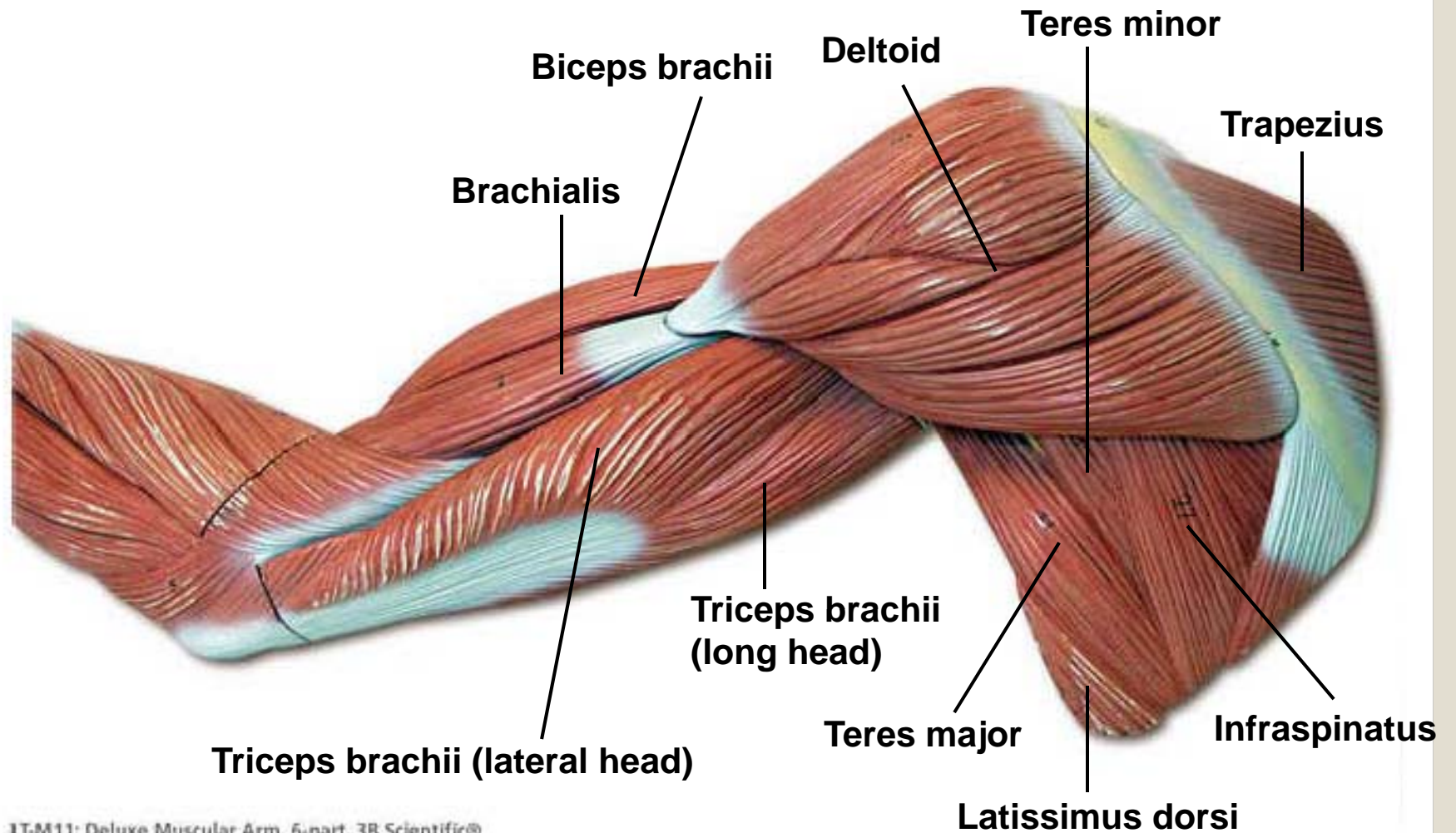

Superficial muscles of the forearm, anterior view, left side



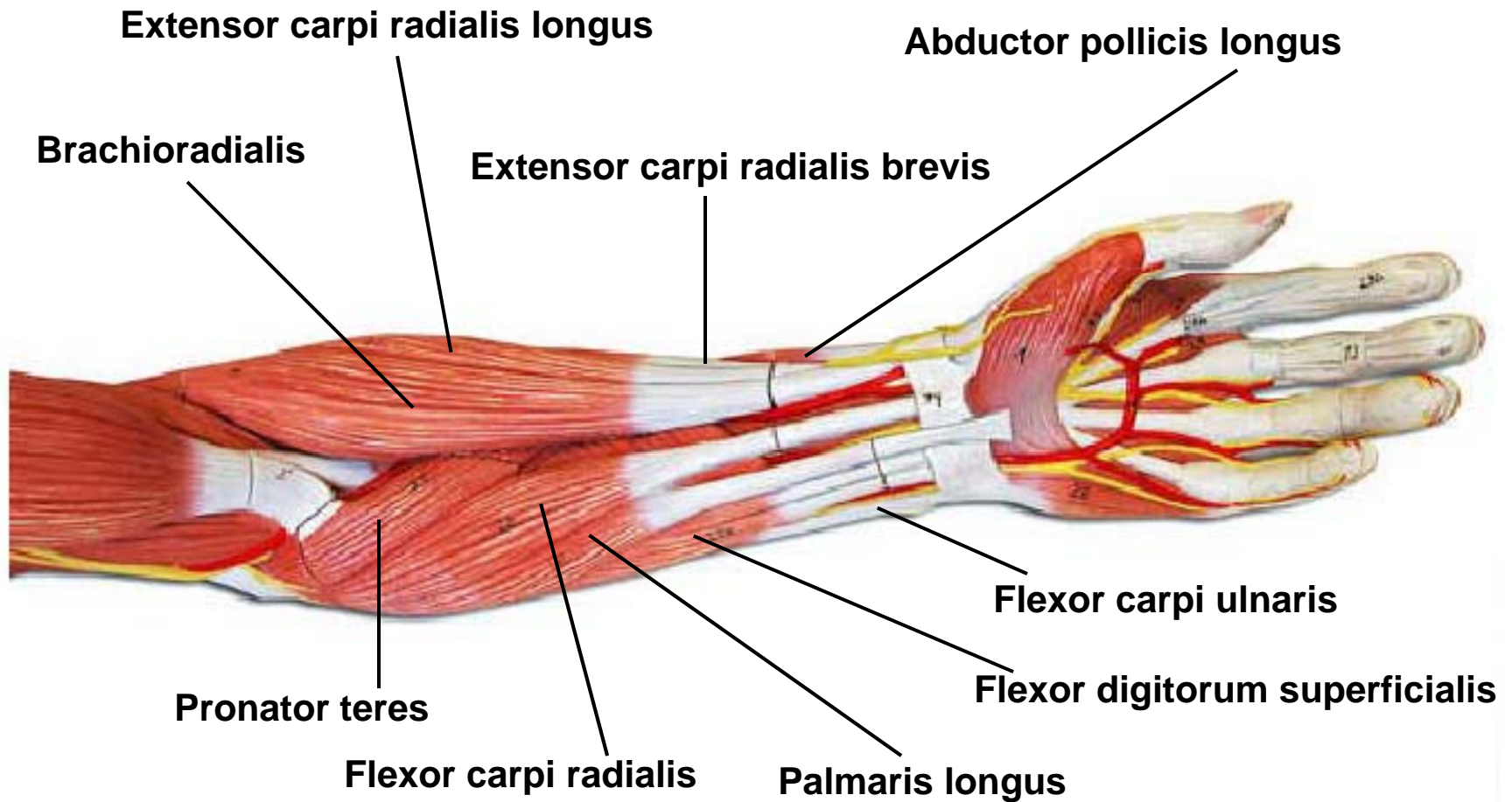

Deep muscles of the forearm, anterior view, left side



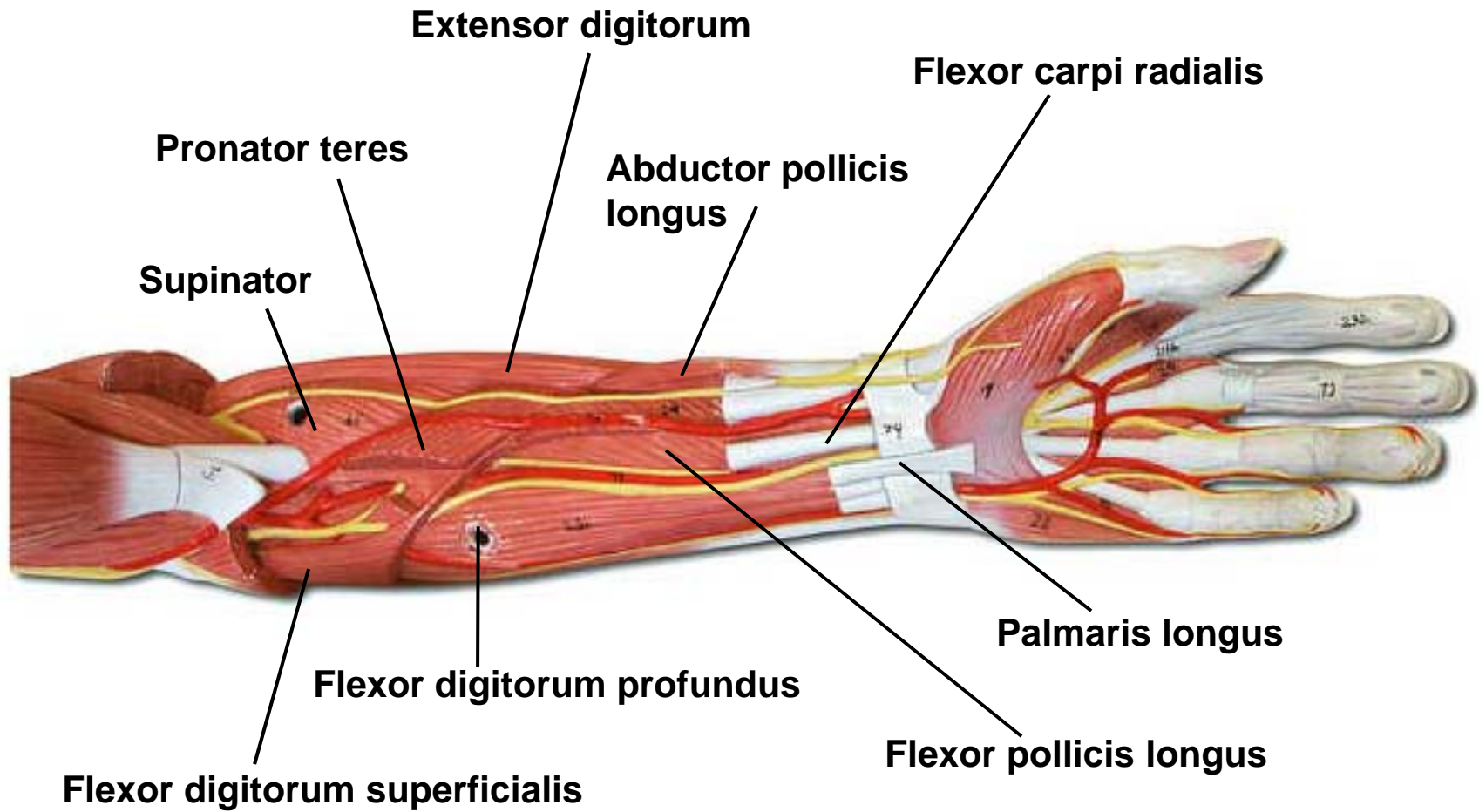

Superficial muscles of the forearm and hand, posterior view, left side



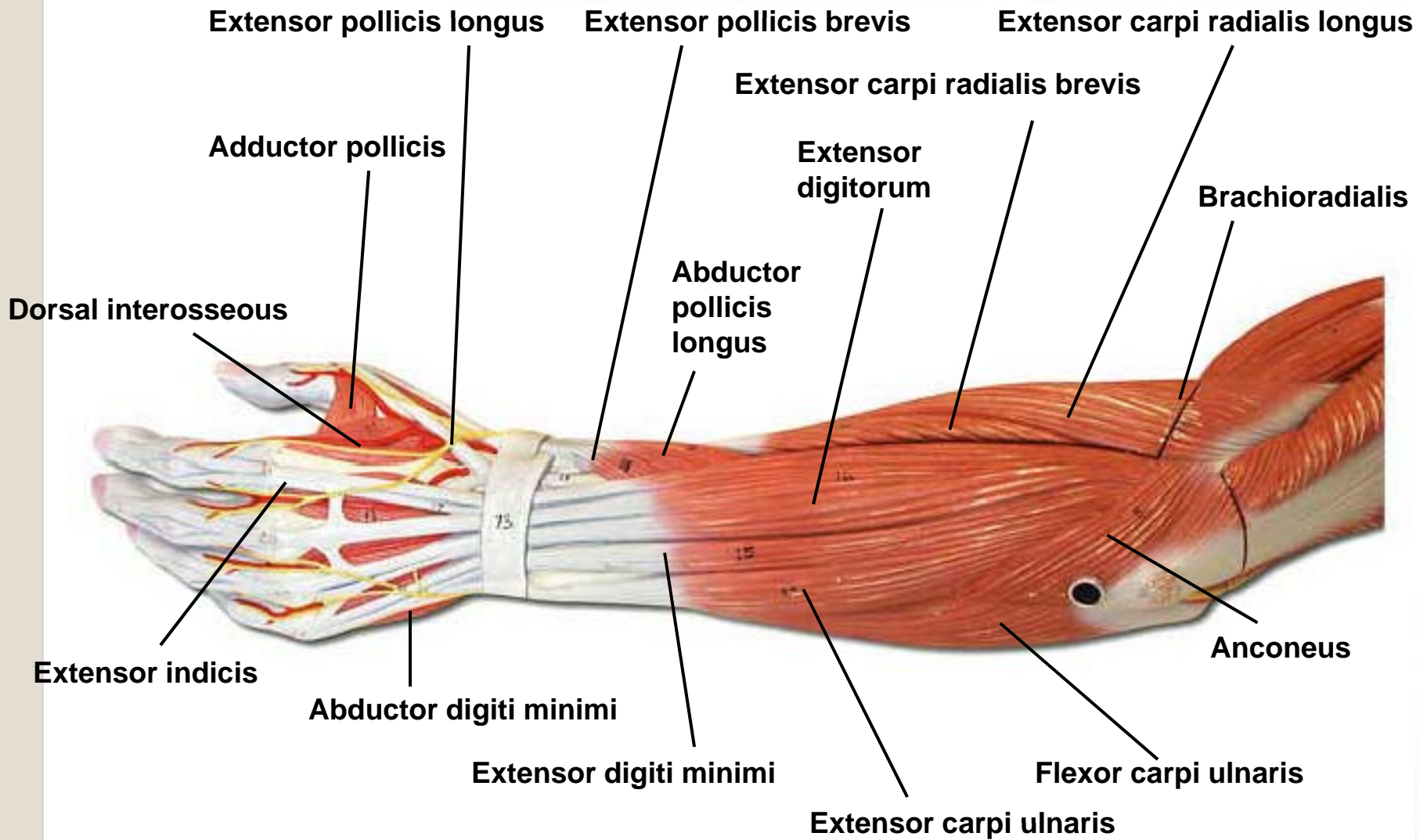

Muscles of the hand, anterior view, left side

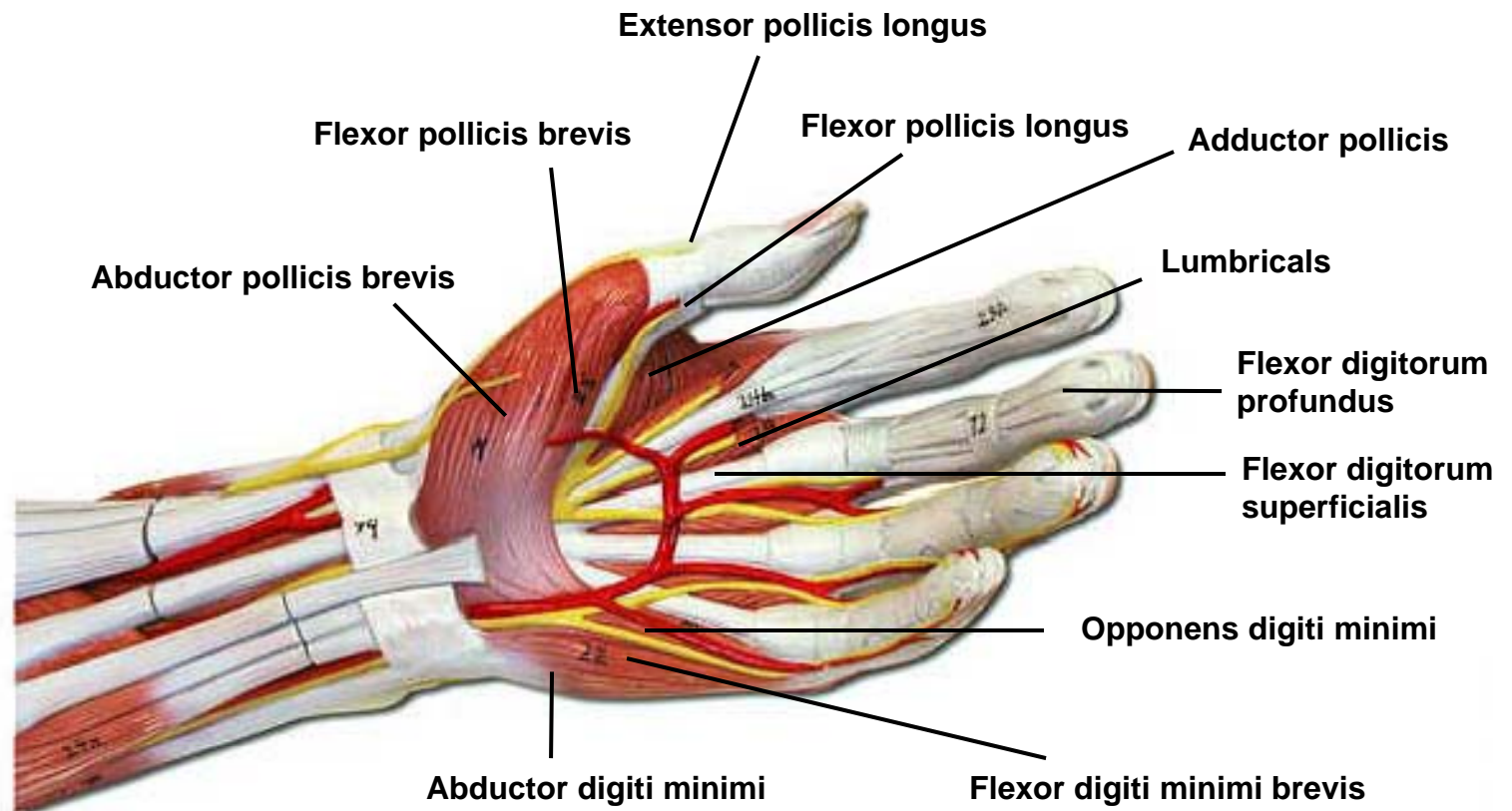

Muscles of the hand, posterior view, right side

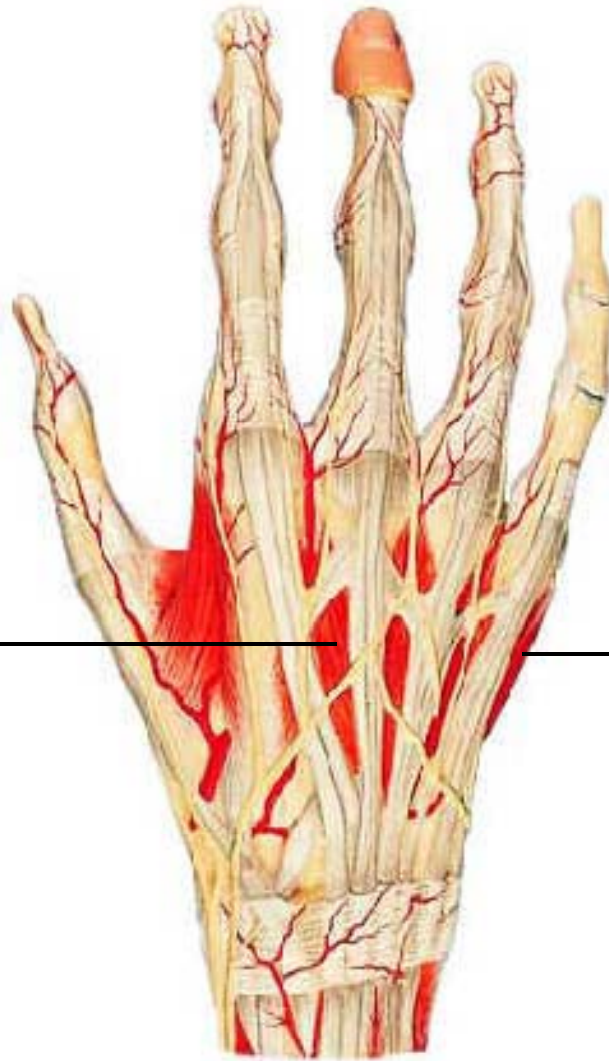

Dorsal interosseus

Abductor digiti minimi



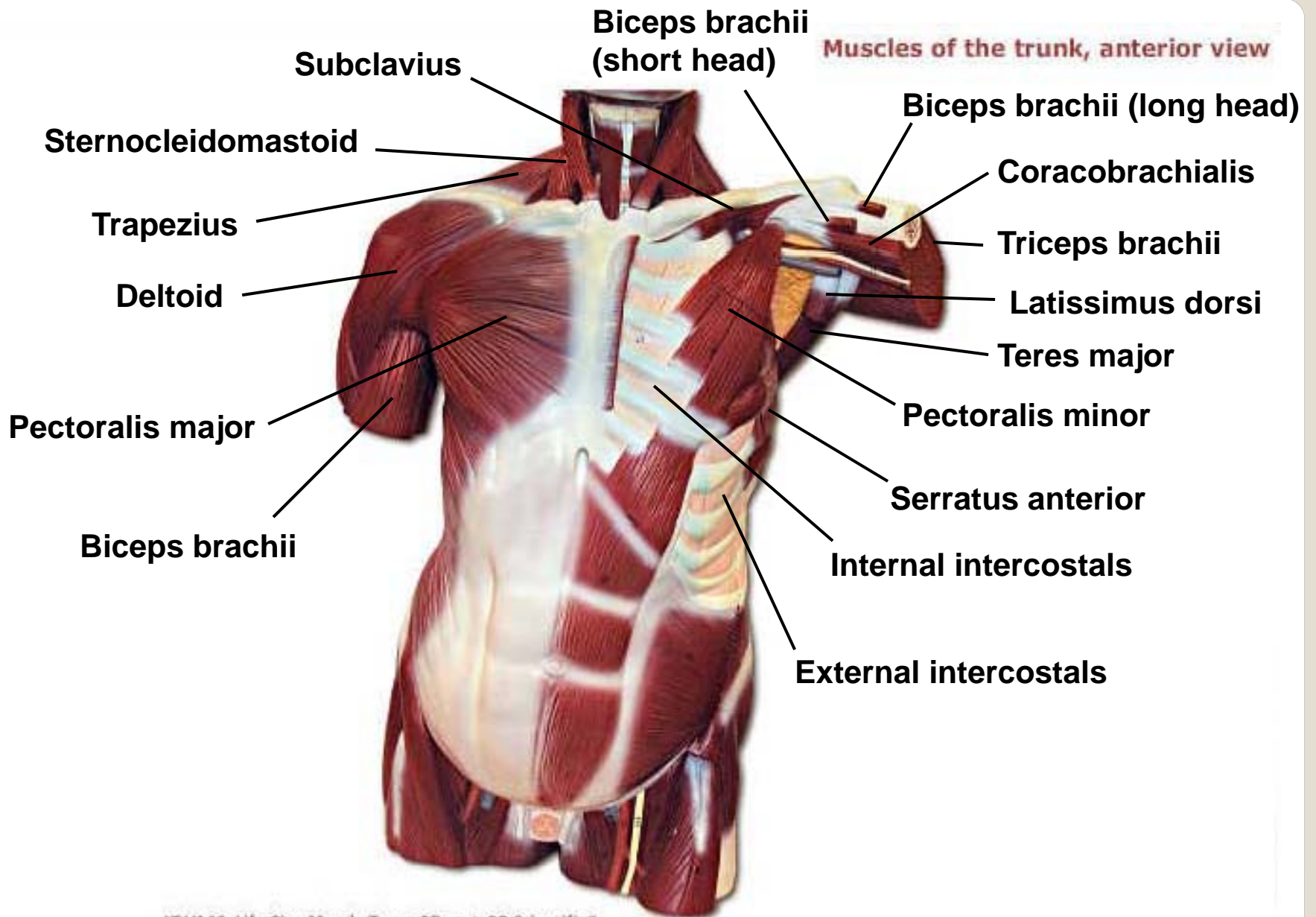

Muscles of the trunk, anterior view



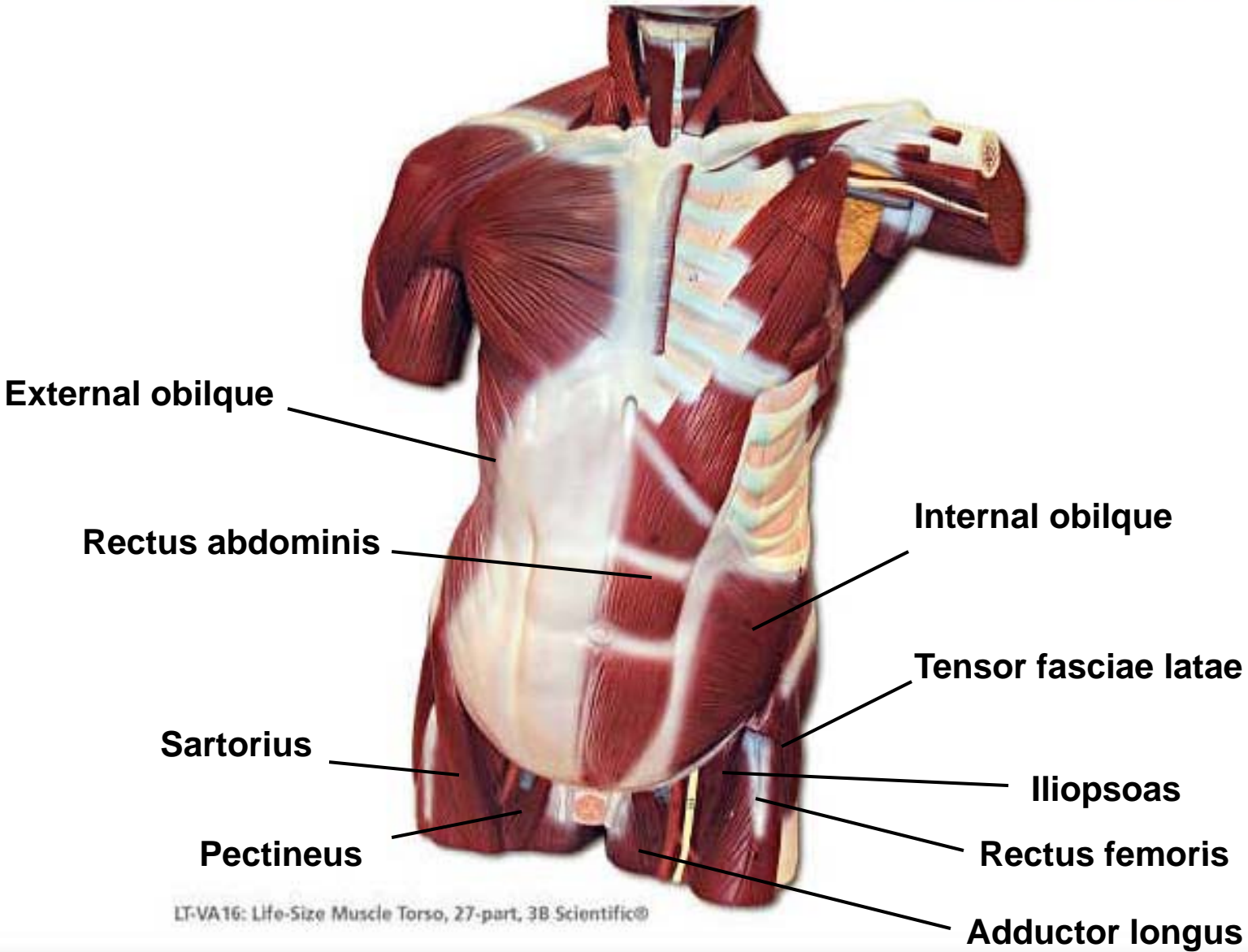

LT-VA16: Life-Size Muscle Torso, 27-part, 3B Scientific®

Splenius capitis

Muscles of the trunk, posterior view

Levator scapulae

Supraspinatus

Infraspinatus

Teres minor

Triceps brachii (lateral head)

Triceps brachii (long head)

Teres major

Serratus anterior

Epicranius (occipital belly)

Rhomboid minor

Trapezius

Rhomboid major

Deltoid

Latissimus dorsi



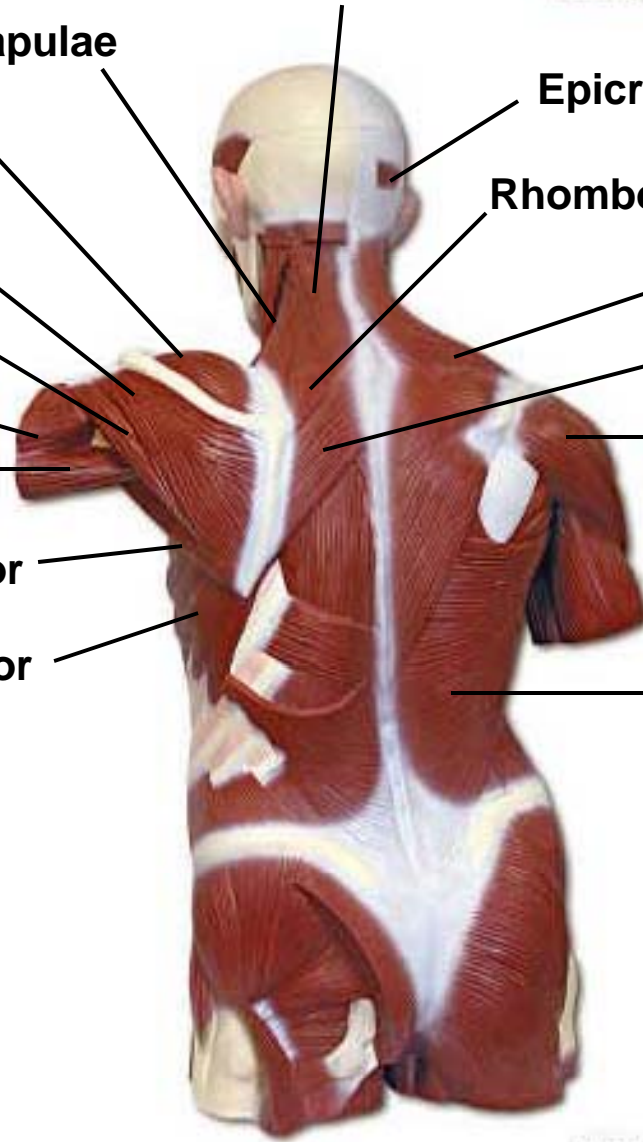

Muscles of the trunk, posterior view



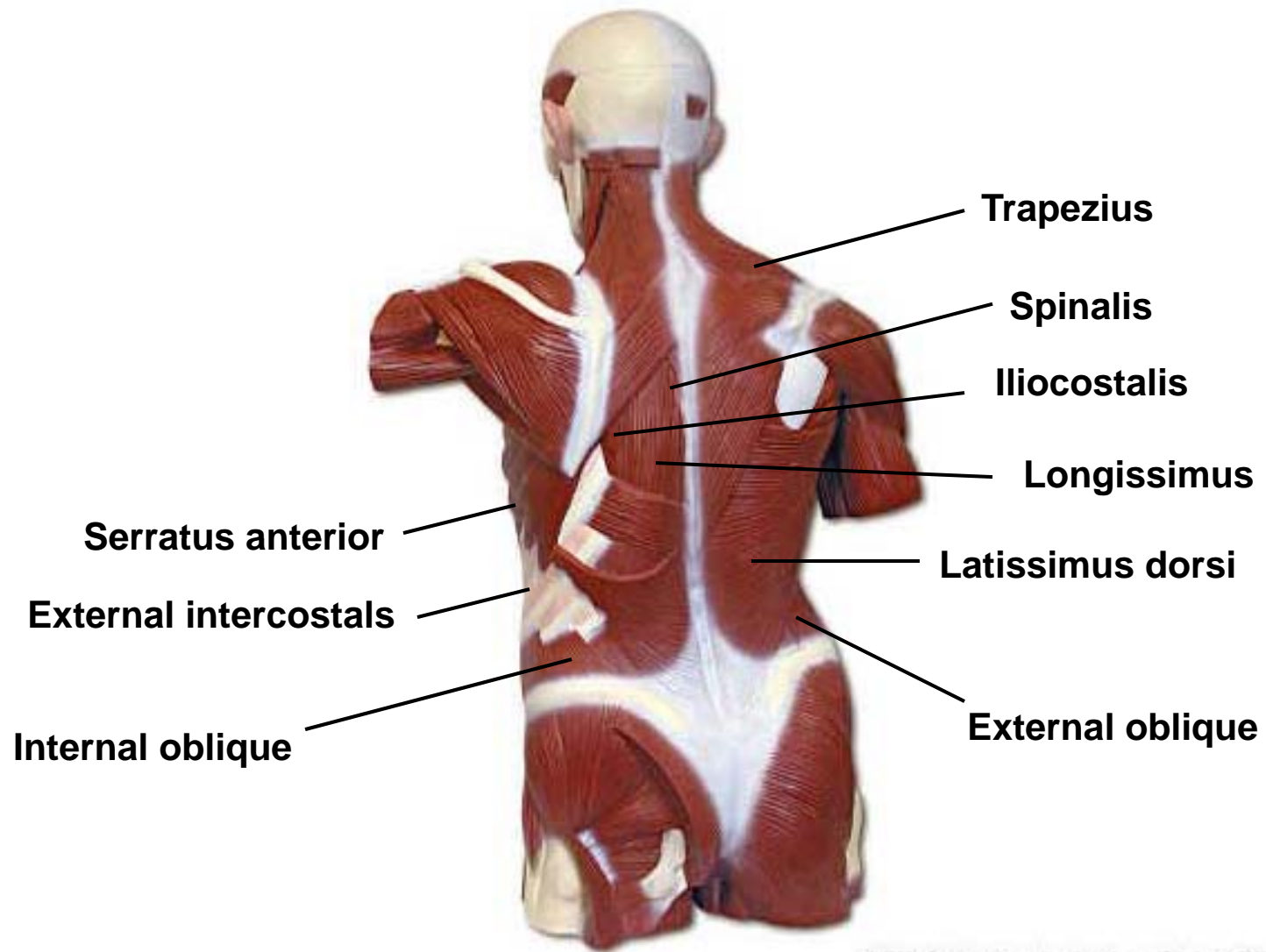

Muscles of the head, neck and trunk; anterior view



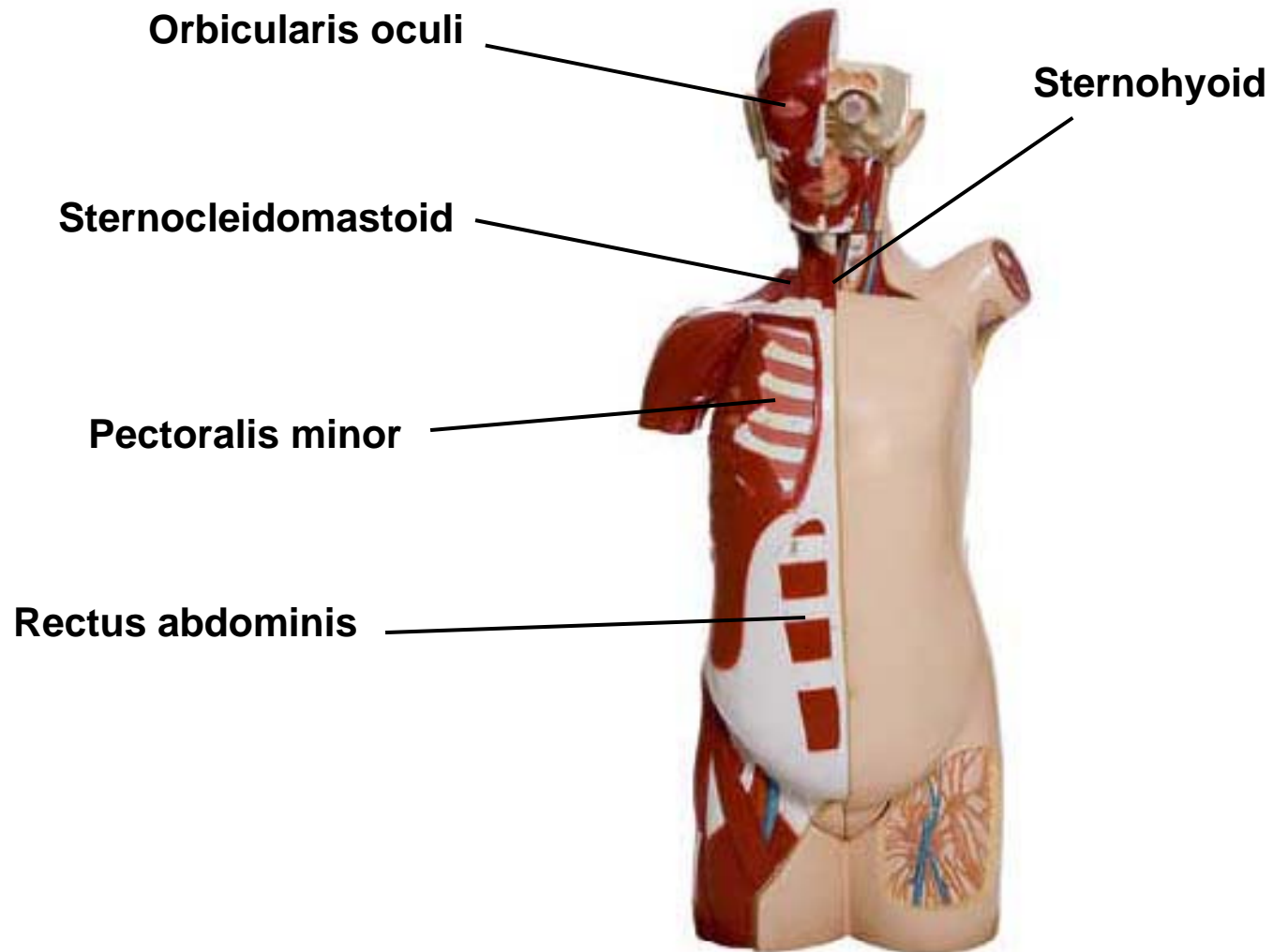

Muscles of the trunk, posterior view



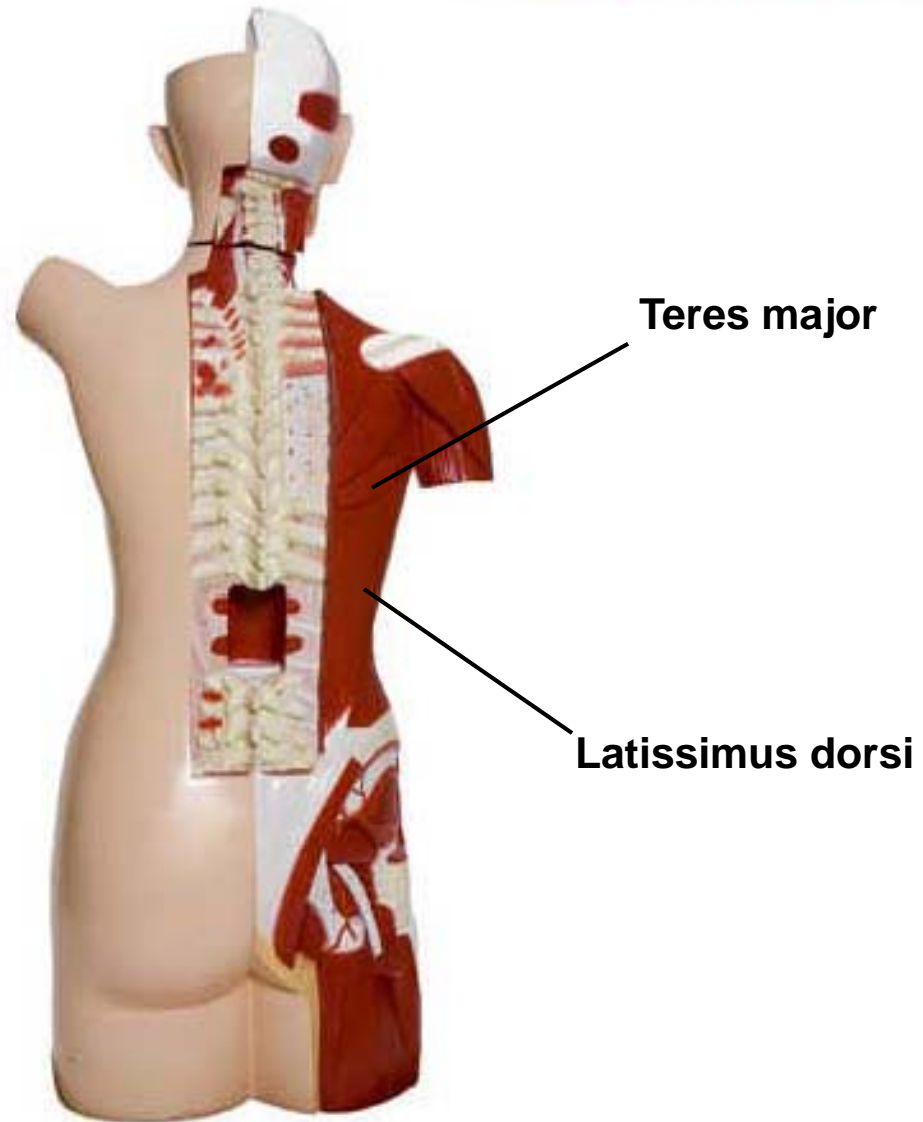

Superficial muscles of the left thigh, anterior view



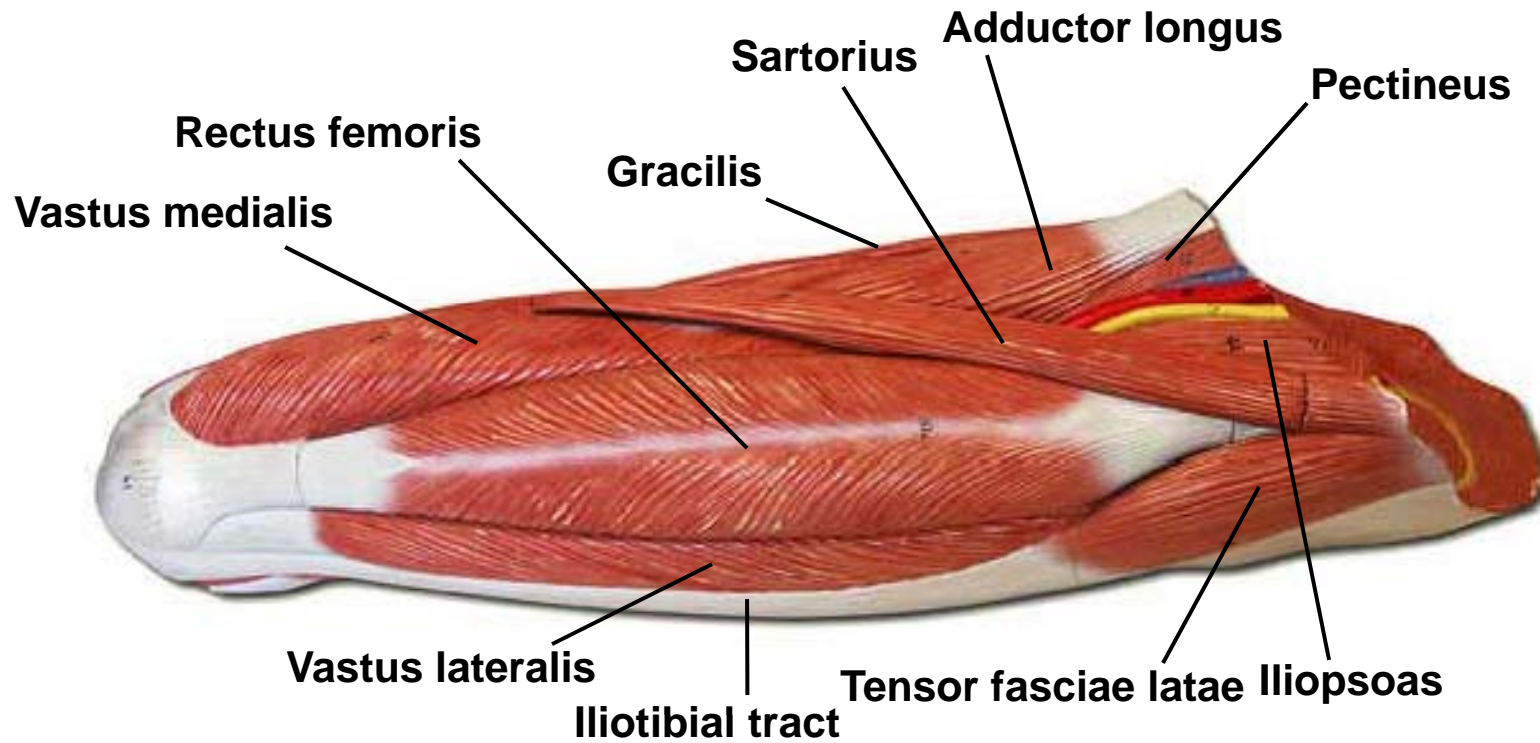

Superficial muscles of the left thigh, posterior view



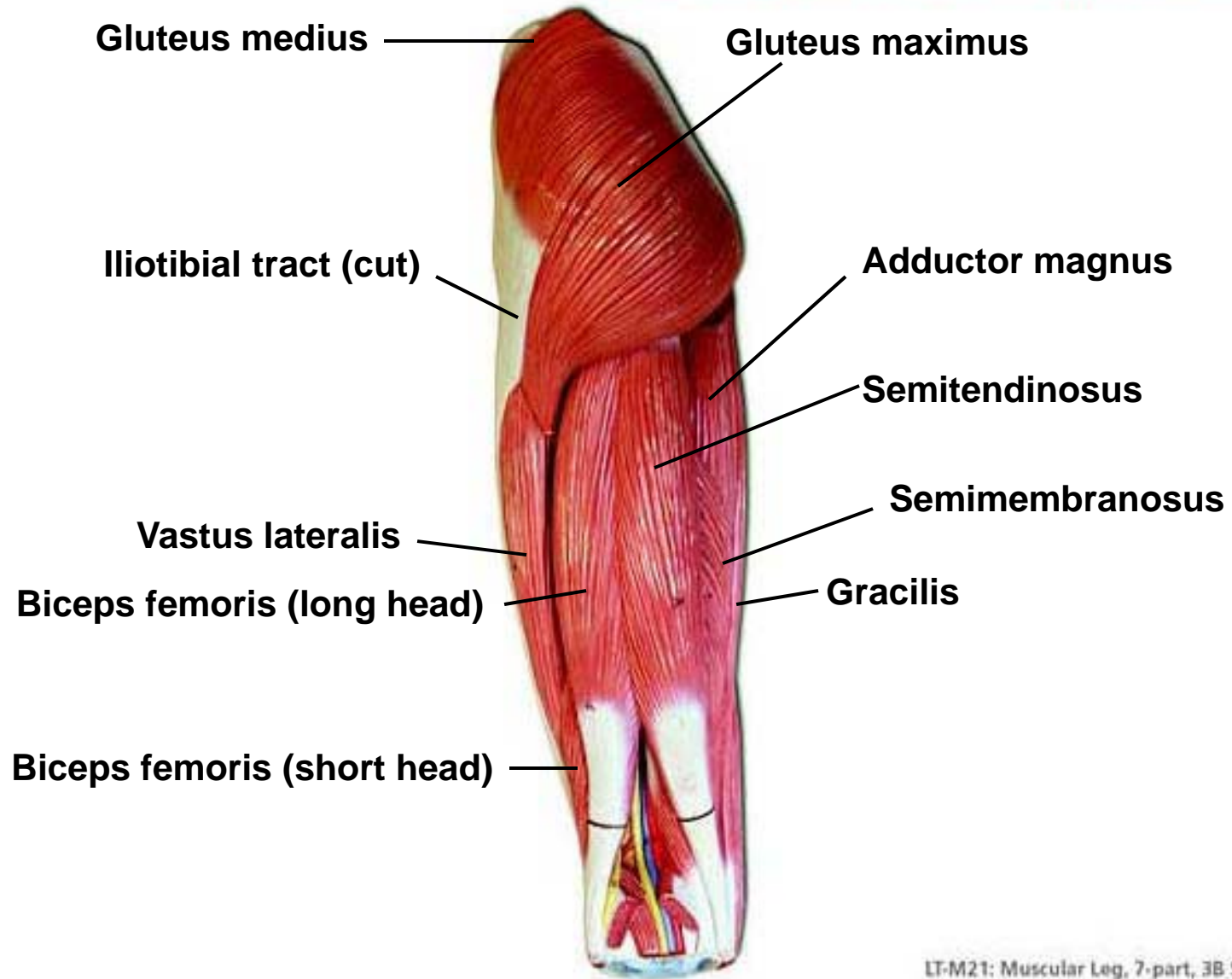

Deep muscles of the left thigh, posterior view



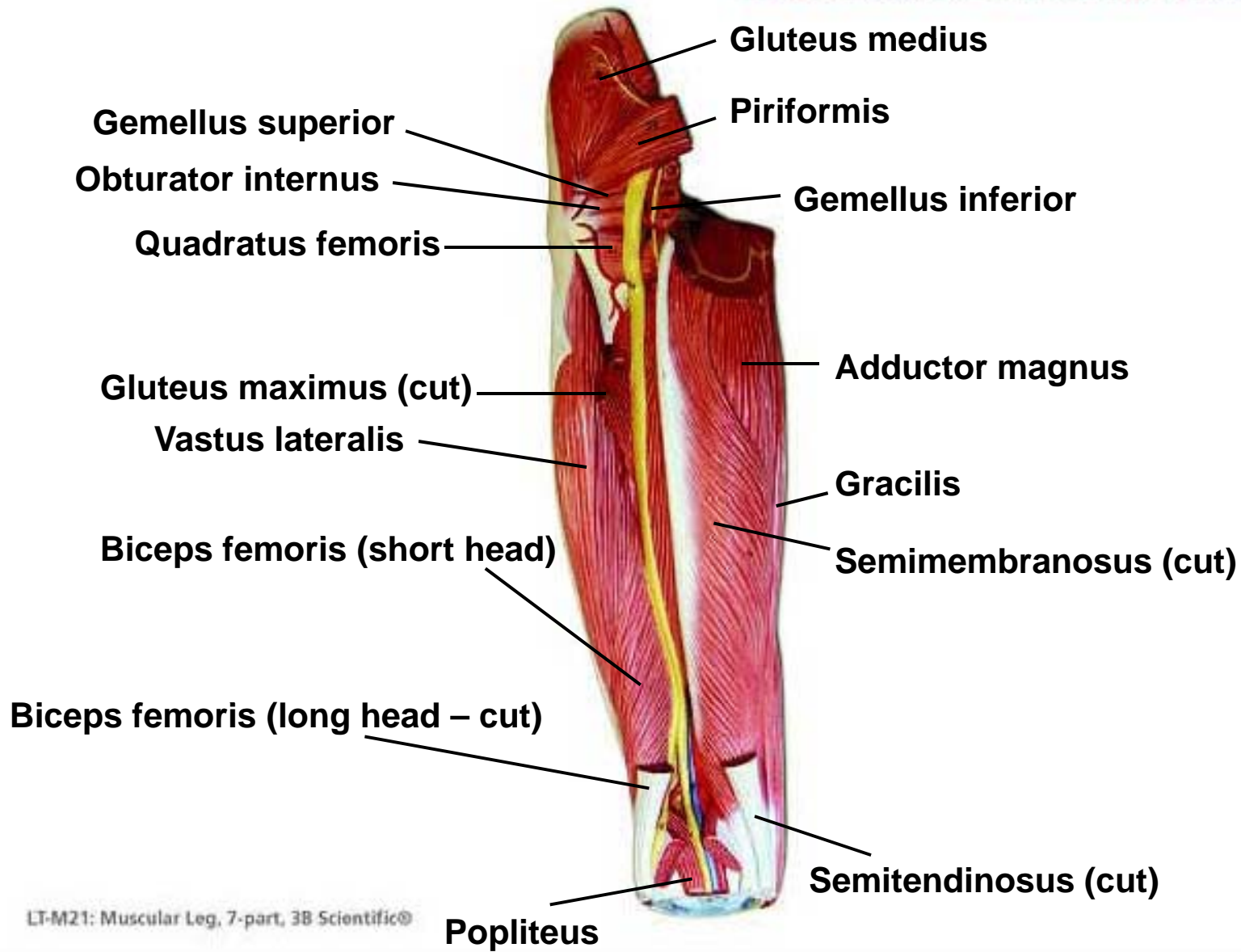

Muscles of the left leg and foot, medial view



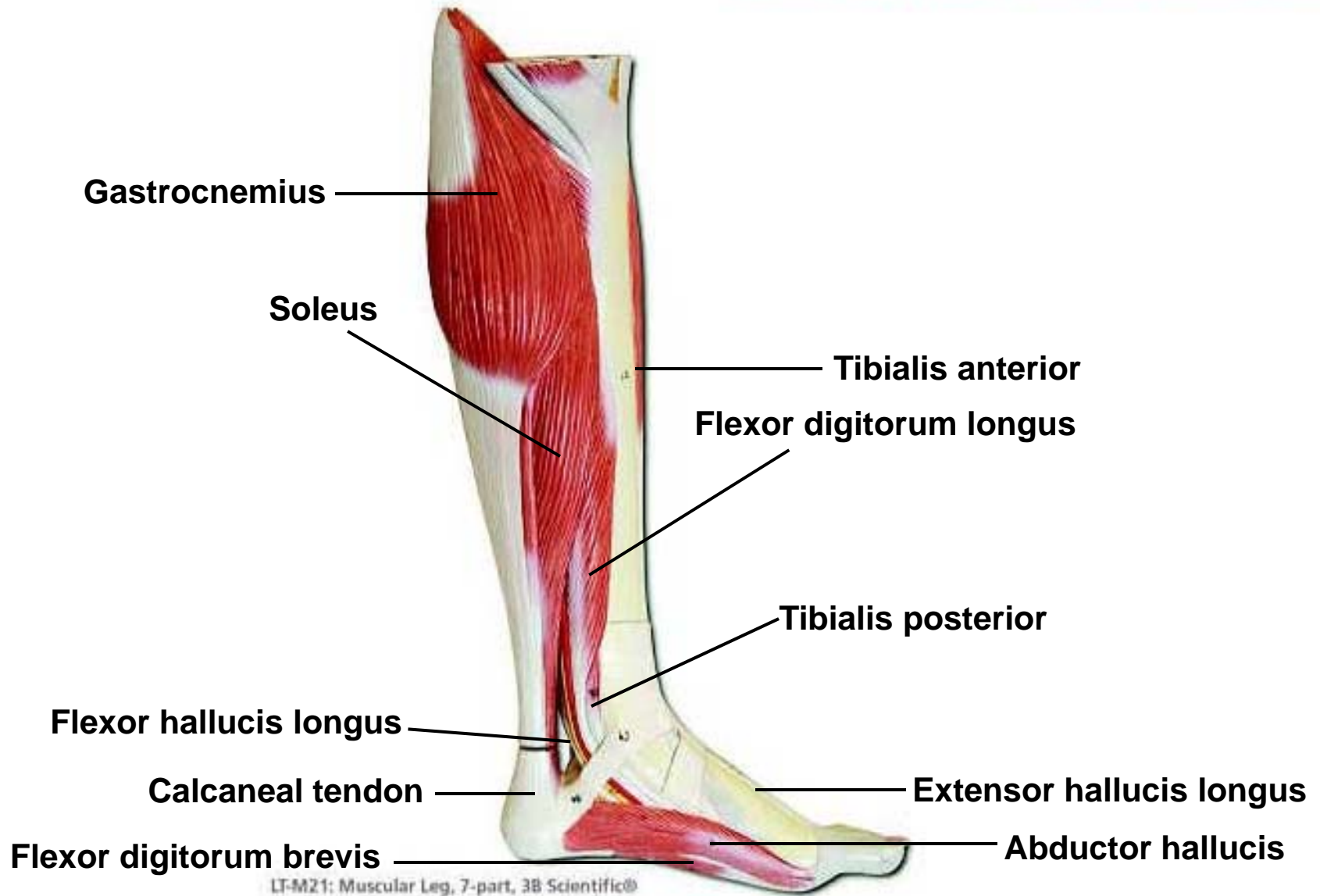

Muscles of the left leg and foot, lateral view



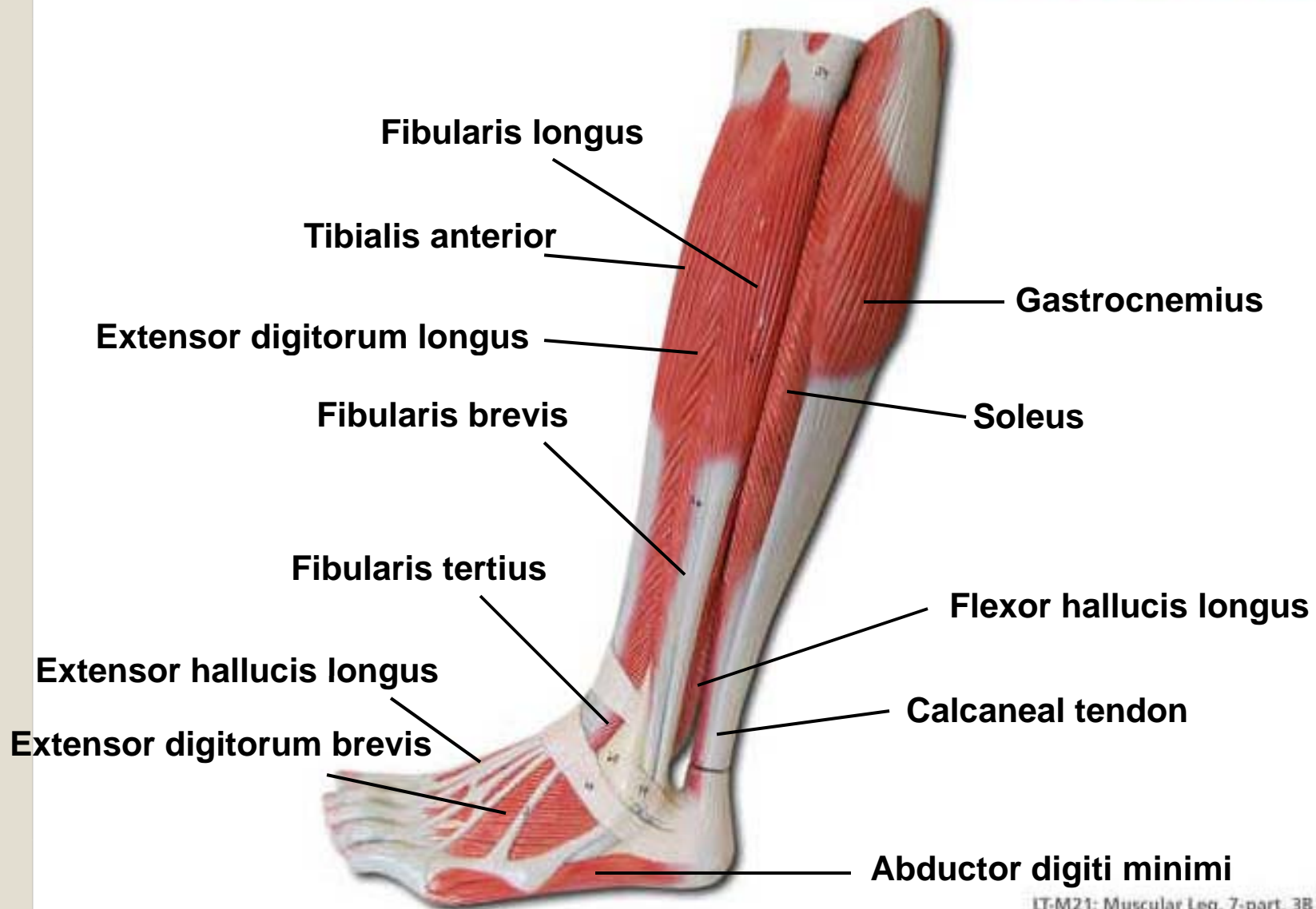

Muscles of the leg, deep posterior view

