Reproductive organs of the male

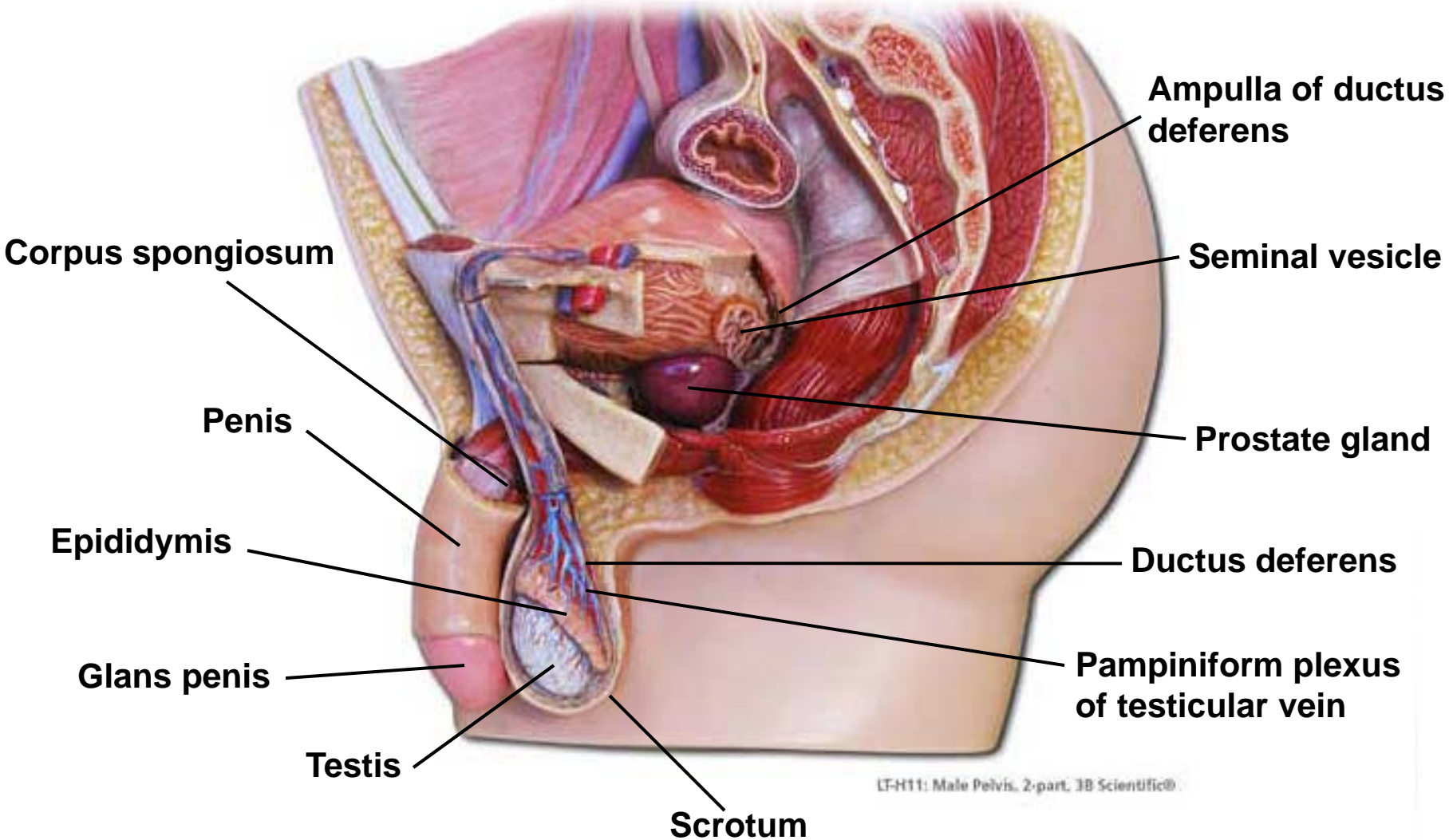

LT-H11: Male Pelvis, 2-part, 3B Scientific®

Reproductive organs of the male, intermediate view



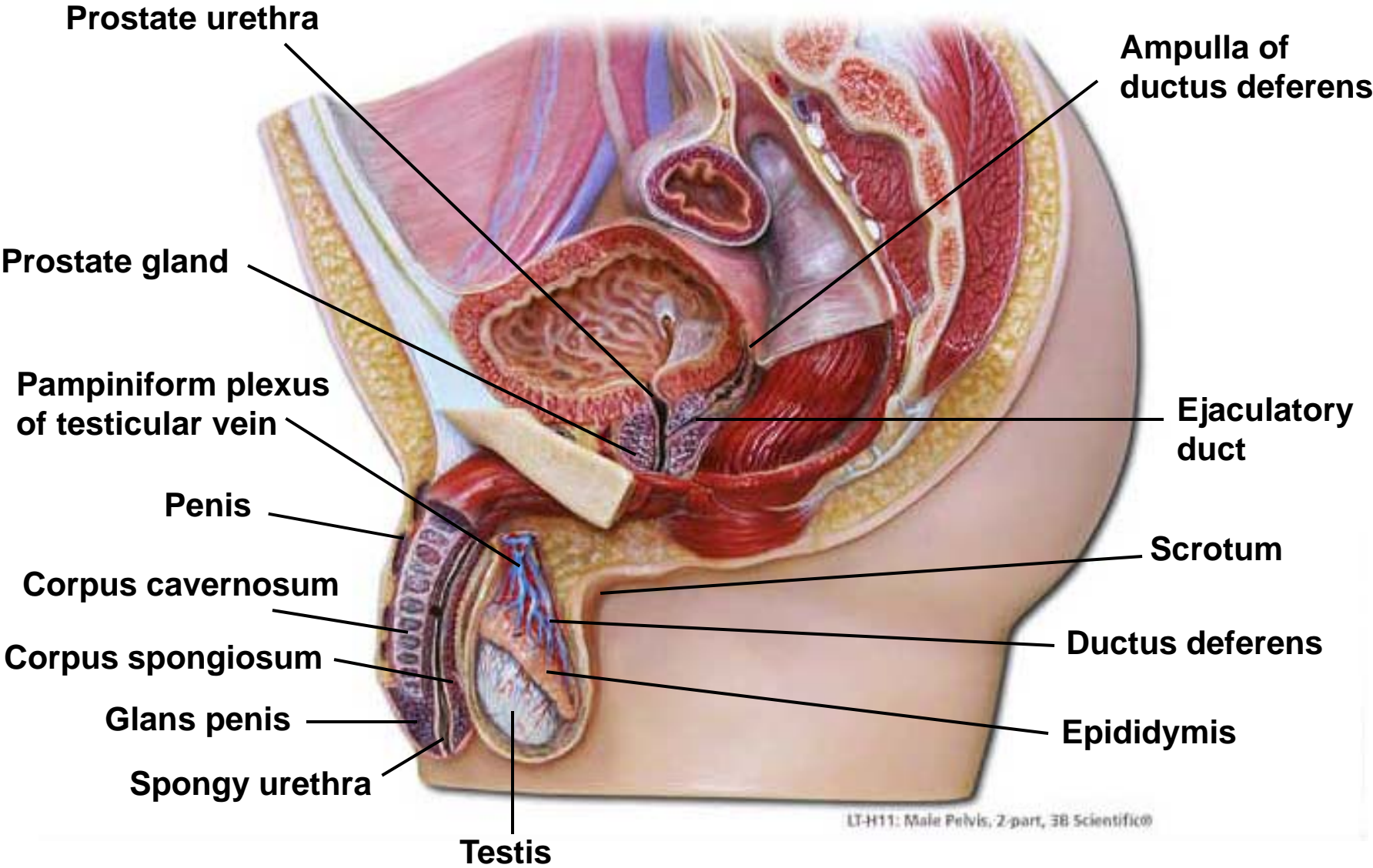

Reproductive organs of the male, deep view



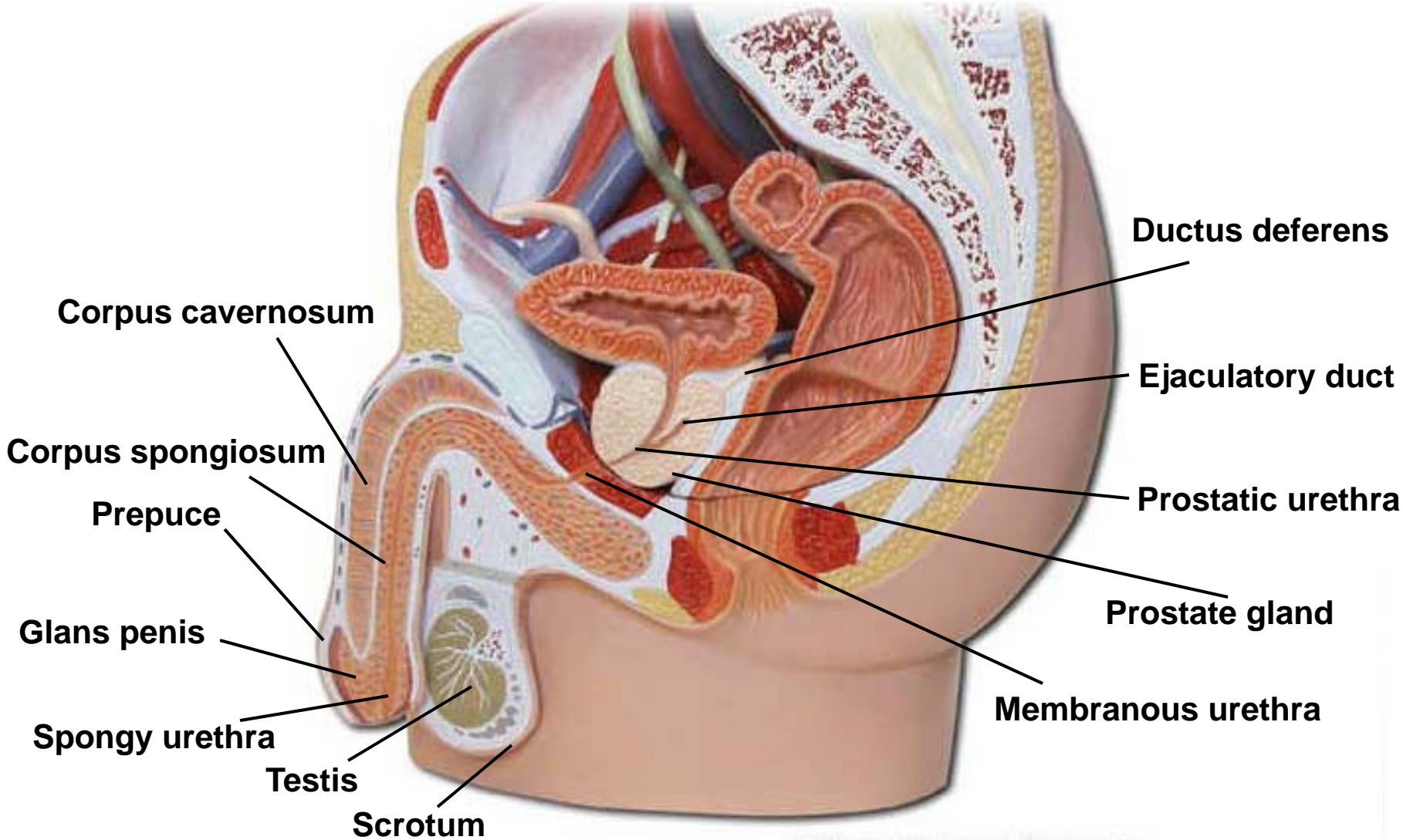

Reproductive organs of the female

Ovarian ligament

Isthmus of uterine tube

Broad ligament (covering the uterus)

Round ligament

Clitoris

Labium minus

Labium majus

Infundibulum of uterine tube

Ampulla of uterine tube

Fimbriae of uterine tube

Ovary

Vagina

Greater vestibular gland

Vestibular gland



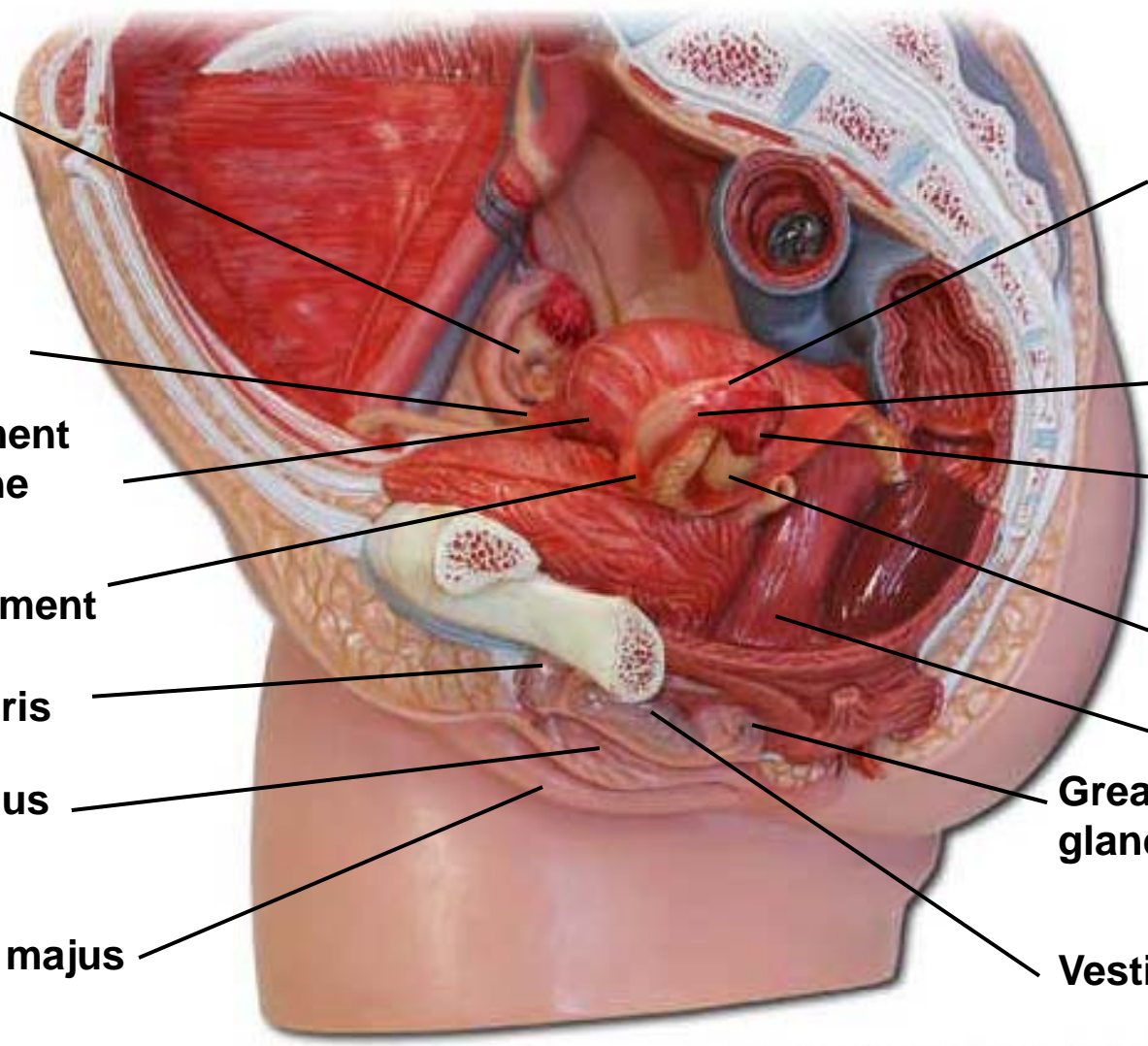

Reproductive organs of the female, intermediate view



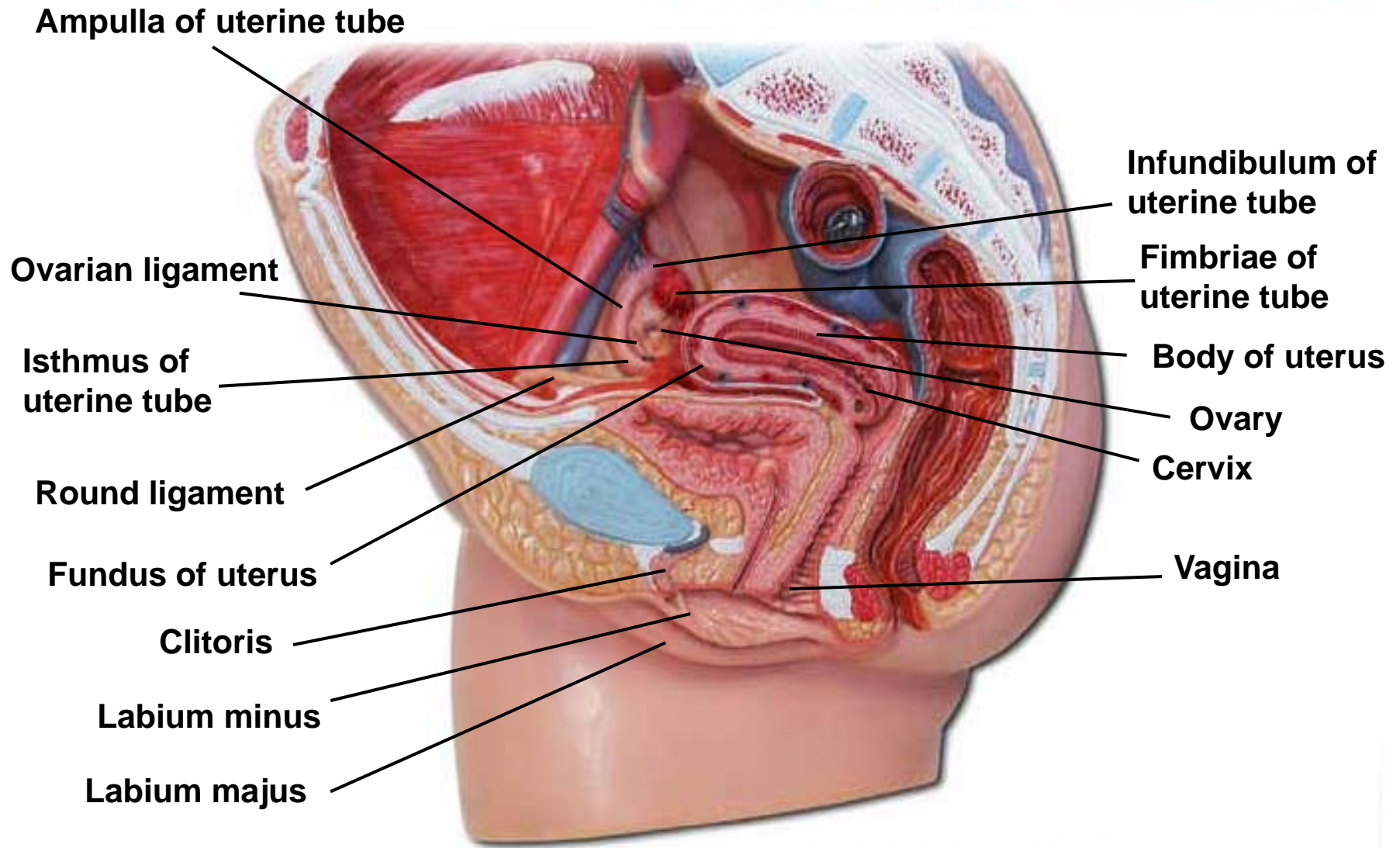

Reproductive organs of the female, deep view



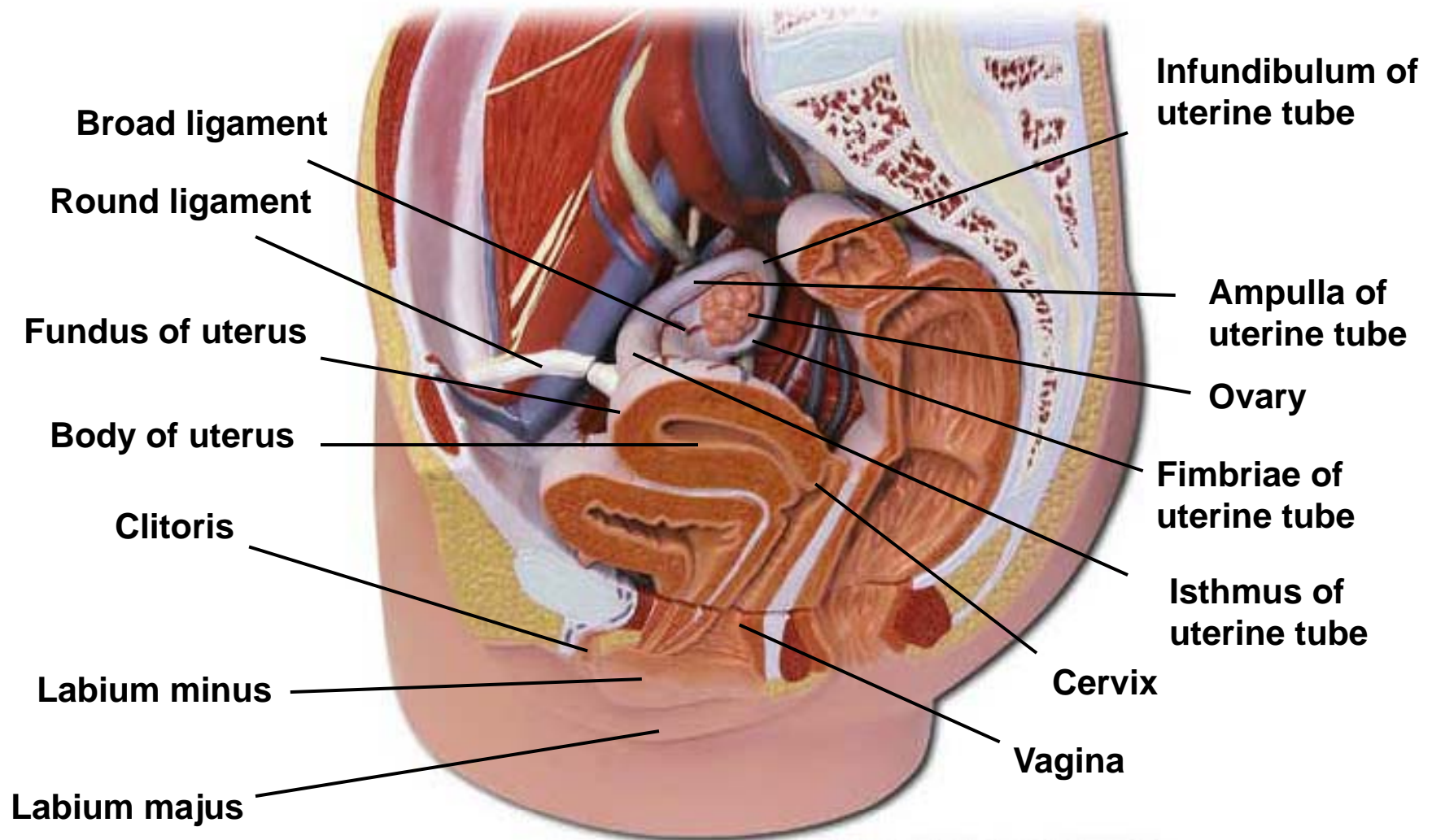

Reproductive organs of the male

